

Distribution Pattern of Acetylcholinesterase in the Caudal Rhombencephalic Nuclei of an air breathing Teleost, *Heteropneustes fossilis*

Anurag Tripathi^{1*} and Matiur Rahman²

¹Department of Zoology, Ranchi College, Ranchi University, Ranchi – 834008, India

²Department of Zoology, Doranda College, Ranchi – 834002

*Corresponding Author E-mail: rahulzau@rediffmail.com

Received: 10.10.2016 | Revised: 19.10.2016 | Accepted: 22.10.2016

ABSTRACT

Teleosts which represent the most prominent and diversified group among actinopterygians, are interesting in many features particularly in their complex nervous system in terms of cytoarchitecture, hodology and number of neurons. Present study has been carried out to histoenzymologically map the caudal rhombencephalic nuclei of Heteropneustis fossilis by employing a modified histochemical technique to visualize acetylcholinesterase containing neurons. It is interesting to mention that in the present investigation, most of the nuclei of medulla oblongata including cranial motor nuclei, reticular and raphe nuclei showed strong activity for acetylcholinesterase. The present investigation has also been compared with that of other vertebrates including fishes studied earlier to set a homology among different rhombencephalic nuclei in the light of recent cytoarchitectural & connectional studies.

Key words: Acetylcholinesterase, Reticular Nuclei, Medulla Oblongata, Neuropil.

INTRODUCTION

Rhombencephalon or the hind brain of teleosts presents a typical vertebrate pattern and consists of metencephalon or cerebellum and myelencephalon or medulla oblongata respectively. Anatomical distinction between rhombencephalic regions is particularly difficult in teleosts due to poor cytological differentiation. Acetylcholinesterase (AChE) activity in the present study is differentially expressed in most of the rhombencephalic neurons & neuropil areas which clearly demarcates cell populations and regions. The distribution of cholinesterases has been carried

out in the brain of several mammalian¹⁻⁵, avian⁶⁻⁹, and reptilian¹⁰⁻¹³ species. Data available on enzyme localization in the brain of fishes¹⁴⁻¹⁶ particularly Indian teleosts is inadequate and scattered. In addition, the cholinergic¹⁷ and non cholinergic¹⁸⁻²¹ roles of acetylcholinesterase, which have been elucidated recently, provide adequate base to functionally correlate its variable distribution in the different rhombencephalic regions. Keeping in view these facts, present histochemical study has been carried out in the caudal rhombencephalic centres of *Heteropneustes fossilis*.

Cite this article: Tripathi, A. and Rahman, M., Distribution Pattern of Acetylcholinesterase in the Caudal Rhombencephalic Nuclei of an air breathing Teleost, *Heteropneustes fossilis*, *Int. J. Pure App. Biosci.* 4(5): 191-201 (2016). doi: <http://dx.doi.org/10.18782/2320-7051.2388>

MATERIALS AND METHODS

Ten adult male *Heteropneustes fossilis* weighing 35-40 gm and ranging in length between 16-20 cm were used in the present study. The animals were maintained in a 12 hours light: 12 hours darkness cycle in tanks at a constant temperature of 28^o C before sacrificing. Experimental procedures were performed according to the guidelines of the Institutional Animal Ethics Committee (IAEC) of Ranchi University. The fish were anesthetized with MS-222 (Sigma, St. Louis, MO) and brains were dissected out by decapitation method. Brains were then post fixed in 0.5% paraformaldehyde and 1.5% glutaraldehyde in 0.1M phosphate buffer for 6 hours at 4^o C. The tissue was then given 2-3 changes in 15% sucrose solution in 0.1M phosphate buffer and stored in the same solution for 2-3 days. 30 micron thick frozen sections were cut by Cryocut (A O Histostat) at - 22^oC and stored serially in 0.1 M phosphate buffer. AChE histochemistry was carried out by using a modified histochemical technique²². After washing in 0.1 M acetate buffer, pH 6.0, sections were incubated at room temperature for 30 minutes in an incubating medium made up of 25 mg acetylthiocholine iodide as substrate for AChE, 32.5 ml 0.1 M acetate buffer (pH 6.0), 2 ml 0.1M sodium citrate, 5 ml 0.03 M cupric sulphate, 9.5 ml double distilled water, 1 ml 0.005 M potassium ferricyanide and 0.2 m M ethopropazine (sigma) as an inhibitor of non specific esterases. After incubation, sections were given five changes of acetate buffer (pH 6.0) then treated with 1% ammonium sulphide. Sections were then given five changes of 0.1 M sodium nitrate then exposed to 0.1% silver nitrate followed by five changes of 0.1 M sodium nitrate again. Sections were then rinsed in acetate buffer and mounted in glycerine. The dark brown coloured patches appeared in sections which designated AChE activity. Omission of the substrate acetylthiocholine iodide was carried out as control for the AChE histochemistry and no residual activity was observed.

RESULTS AND DISCUSSION

Caudal rhombencephalon in the presently studied fish comprises the motor nuclei of cranial nerves, nuclei of octavo-lateral area, raphe and reticular nuclei. All these are the part of medulla oblongata and most of the nuclei showed AChE positive neurons. Reticular formation presented very large nuclear area which is rostrocaudally extended adjacent to medial longitudinal fascicle (MLF) (Fig 1-4). It comprises reticular nuclei, raphe nuclei and the mauthner cells. Intermediate reticular nucleus (ImRN) showed very large sized, round or ovoid somata with high dendritic processes extending almost in all adjacent areas including octavolateral area and mauthner cells. (Fig 1,7B) This nucleus showed very high intensity. Inferior reticular nucleus (IRN) showed intense activity within its cell bodies, dendrites and neuropil.(Fig 4). Mauthner cells also showed strong activity, though their lateral and ventral dendrites were moderately stained (Fig 7B). The medial longitudinal fascicle (MLF) was totally devoid of AChE in entire rostrocaudal extensions (Fig 2-6). Octavolateral area of caudal rhombencephalon showed one of the highest densities of AChE positive neurons (Fig 1). Magnocellular octaval nucleus (MaON) which is located dorsolateral to IRN and ventrolateral to lobus caudales (LCa) and corpus cerebella (CC) showed large sized AChE positive neurons and highly ramified axonal and dendritic processes extended to other nuclei of medulla oblongata (Fig 2,7C). Descending octaval nucleus (DON) which is located ventral to MaON showed moderate intensity for AChE (Fig 3), but it received dendritic processes from secondary octaval nucleus (SO) and magnocellular octaval nucleus (MaON) which were AChE positive (Fig 3). Posterior octaval nucleus (POC) which appears in caudal parts and is located ventrolateral to vagal lobe and vagal motor nucleus showed intense AChE activity (Fig 5). Facial motor nerve (NVIIIm) which is located ventral to secondary octaval nucleus in caudal sections showed medium sized somata with ventrally and ventrolaterally oriented dendritic

processes. This nucleus demonstrated very high activity for AChE (Fig 2-3). Caudal to the octavolateral area and adjacent to intermediate reticular nucleus, secondary gustatory tract (SGT) nuclei are located which showed very large sized somata extended ventrolaterally in rostrocaudal parts (Fig 2-3). These nuclei showed very high intensity for AChE particularly in their neuropil and somata (Fig 7C, 7D). Fascial lobes (FL) showed very high intensity with small sized diffused somata (Fig 1-2, 7A). Lateral line lobes showed scattered medium sized cell bodies with high AChE intensity (Fig 1) Vagal Lobe (Lx) which is located in caudal sections also showed very high intensity for AChE (Fig 6, 7F). Vagal motor nucleus (Xm) and vagal reticular region (Xr) which are ventrally located to vagal lobe also showed very high intensity for AChE (Fig 4, 7F). Medial funiculus nucleus (MFN) which is ventrally placed to vagal lobe also showed intense activity for AChE along with ventral horn which also demonstrated intense reaction for AChE (Fig 6).

However, present observations regarding AChE histochemistry are comparable to that of other vertebrate groups from the view point of discussion. In the medulla oblongata, motor neurons of fascial nucleus which showed strong activity for AChE are reported to be cholinergic in lampreys²³, elasmobranch²⁴, teleosts²⁵⁻²⁸, amphibians²⁹, reptiles³⁰⁻³¹, birds⁸⁻⁹, and mammals³²⁻³⁴. It is suggested therefore that motoneurons of cranial nerves are cholinergic throughout vertebrate phylogeny. The superior reticular nucleus also showed very strong AChE activity. Acetylcholinesterase positive cells were also observed in the superior reticular nucleus of zebrafish²⁵, which also showed ChAT (choline-acetyl transferase) positive cells in the same nuclei. These findings are in agreement with the observations described in other teleosts²⁵⁻²⁸. This nucleus projects to the superficial pretectal nucleus, contralateral preoptic nucleus and optic tectum in other cyprinids²⁷, and these nuclei and regions are reported to be AChE positive in present investigations.

Intermediate and inferior reticular nuclei displayed very strong AChE activity in our study. Similar results were obtained in zebrafish²⁵ but no ChAT immunoreactive cells were detected. In cyprinids the afferents from optic tectum are reported in these two nuclei³⁵⁻³⁶. These two reticular nuclei also receive afferents from cerebellum³⁷. Cholinergic cells are reported to be present in intermediate and inferior reticular nuclei in lampreys²³, elasmobranch²⁴, teleosts²⁷⁻²⁸, amphibians²⁹, reptiles³⁰⁻³¹, birds⁸⁻⁹ and mammals³⁸⁻³⁹. It is presumed therefore that these two nuclei are cholinergic in nature. Mauthner cells which are located in the rostral octavolateral region, showed intense AChE activity in the fish studied. They mediate fast escape motor responses, important in predator avoidance after reception of unexpected vibrational/visual stimuli⁴⁰. In zebrafish, mauthner cells showed AChE positively but ChAT negativity²⁵. It may be due to alternate multiple roles of AChE other than cholinergic function^{18, 21}.

In our results most of the nuclei of octavolateral area except descending octaval nucleus and anterior octavolateral nucleus, showed strong activity for AChE. Thus AChE positive cells were detected in the medial and posterior octavolateral nuclei, secondary octavolateral nucleus and anterior, magnocellular octavolateral nuclei. Nuclei within the octavolateral area receive profuse ChAT immunoreactive innervations which could mediate the cholinceptive nature of the AChE positive neurons within the aforesaid nuclei²⁵. In the teleosts, studied hitherto, cholinergic cells in the octavolateral area are absent or poorly developed²⁵⁻²⁷. Nonetheless the octavolateral area contains abundant cholinergic cells in dog fish²⁴. In other vertebrate groups cholinergic cells appear in very concrete regions^{8-9, 29, 33-34}. It is suggested therefore that the presence of cholinergic cells in the octaval region may be a primitive feature of vertebrates. A reduction of these populations is observed in tetrapods whereas teleosts may have lost these populations secondarily²⁵. Among the other

caudal rhombencephalic nuclei, fascial lobes, vagal lobes and lateral line lobes, vagal motor nucleus, vagal reticular nucleus and medial funiculus nucleus showed very strong AChE activity in the present study. The presence of cholinergic cells in the visceromotor column is common in all vertebrates studied to date²³⁻²⁸. ChAT immunoreactive motoneurons of the nucleus of the spinooccipital nerve in Zebrafish overlap rostrally with the caudal most portion of the ChAT immunoreactive vagal motor nucleus²⁵. This nucleus shows cholinergic neurons in other fish^{23-24, 28, and 41}. It is suggested therefore that most of the

caudal rhombencephalic motor nuclei are cholinergic in function.

In addition to the main role of AChE i.e. hydrolysis of acetylcholine in to choline and acetate¹⁷, many other findings have shown that AChE hydrolyses substance P, met and leu-enkephalin and could degrade other neuropeptides as well¹⁸⁻¹⁹. Moreover AChE can facilitate neurite growth during embryogenesis²⁰. It also acts as neuronal adhesion protein²¹. These facts could explain the very wide spread staining, observed in different rhombencephalic nuclei which may be noncholinergic or cholinceptive in nature.

Table: Acetylcholinesterase Activity in the caudal rhombencephalic nuclei of *H. fossilis*

S. No.	Name of Nuclei	Abbreviation	AChE - activity	Fig. No.
1.	Fascial motor nucleus	NVIIIm	++++	2,3
2.	Intermediate reticular nucleus	ImRN	++++	1,7B
3.	Inferior reticular nucleus	IRN	+++	2,3
4.	Mauthner cells	MA	+++	1,7B
5.	Magnocellular octaval nucleus	MaON	+++	2,7B
6.	Descending octaval nucleus	DON	++	3
7.	Secondary octaval nucleus	SO	+++	7C
8.	Posterior octaval Nucleus	POC	+++	5
9.	Secondary gustatory tract	SGT	++++	1-3, 7C, 7D
10.	Fascial lobes (1-5)	FL 1-5	+++	1,7A
11.	Lateral line lobes	LLB	+++	1
12.	Vagal lobe	LX	++++	5-6, 7F
13.	Vagal motor nucleus	Xm	+++	4, 7F
14.	Vagal reticular nucleus	Xn	+++	4
15.	Medial funiculus nucleus	MFN	+++	6

Note: ++++ = Very Intense, +++ = Intense, ++ = Moderate

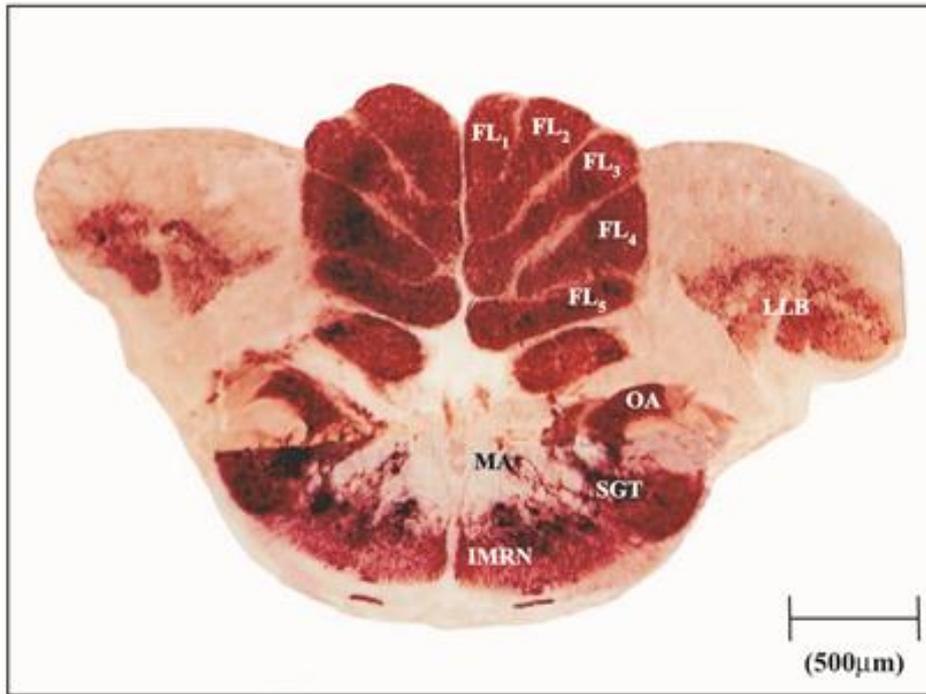

Fig. 1



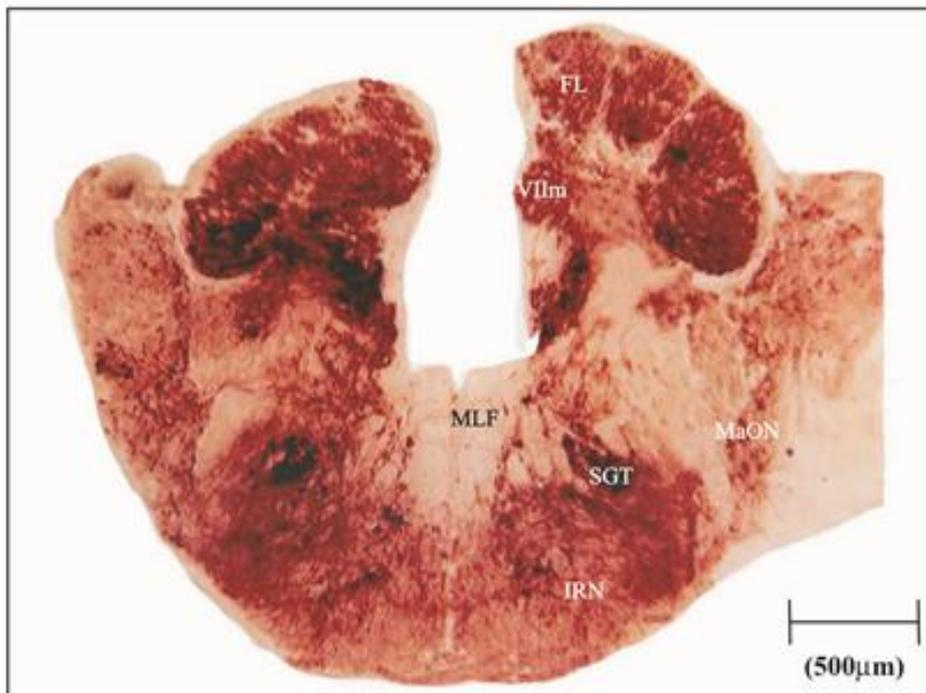

Fig. 2

Fig. 1-2: Photomicrographs of 30 μm thick cryocut transverse sections passing through rostrorocaudal region of rhombencephalon. 4X

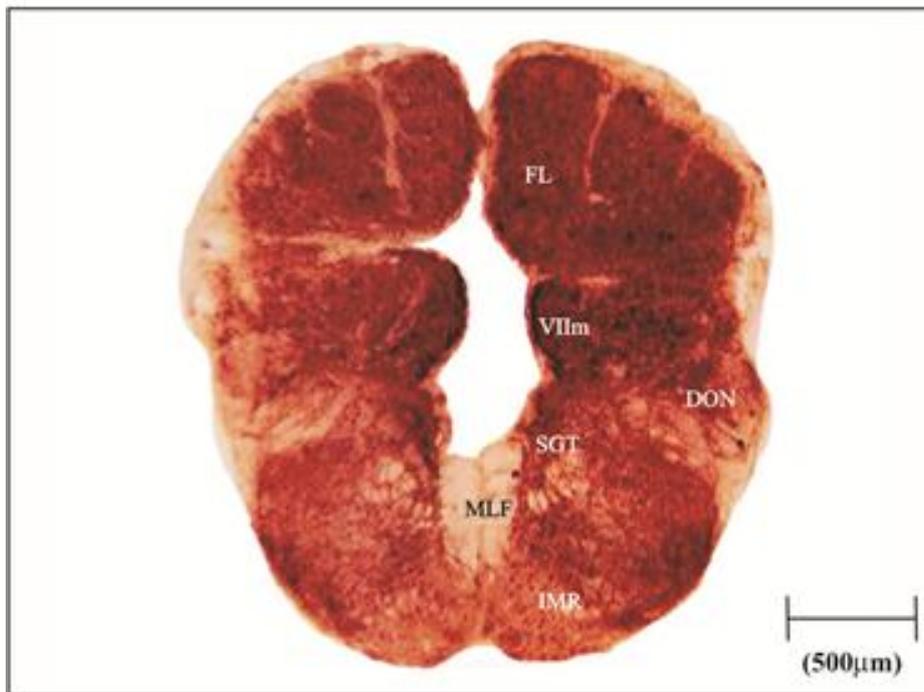

Fig. 3

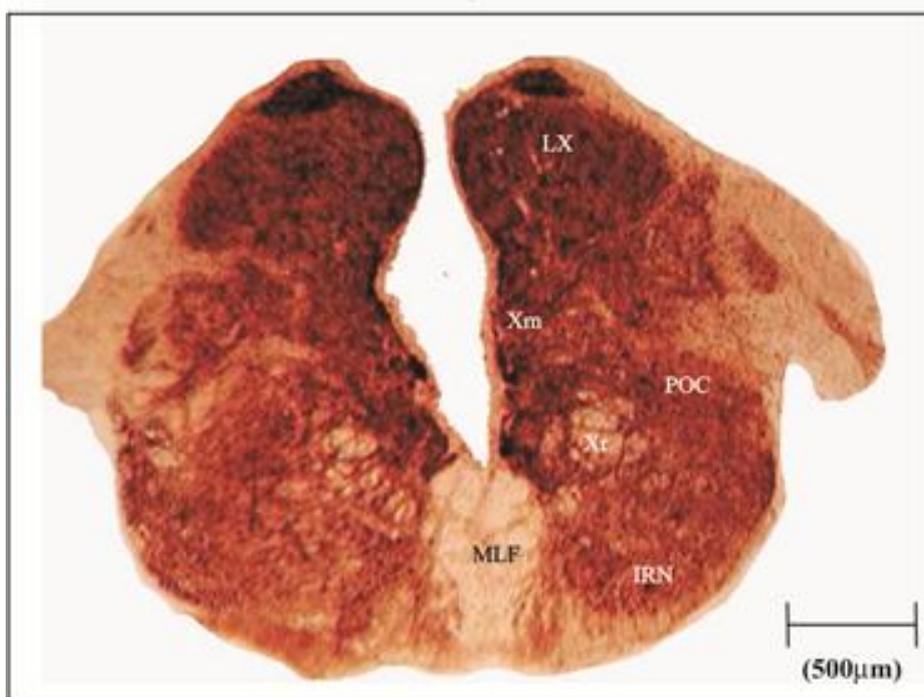

Fig. 4

Fig. 3-4: Photomicrographs of 30 μm thick cryocut transverse sections passing through middle region of rhombencephalon. 4X

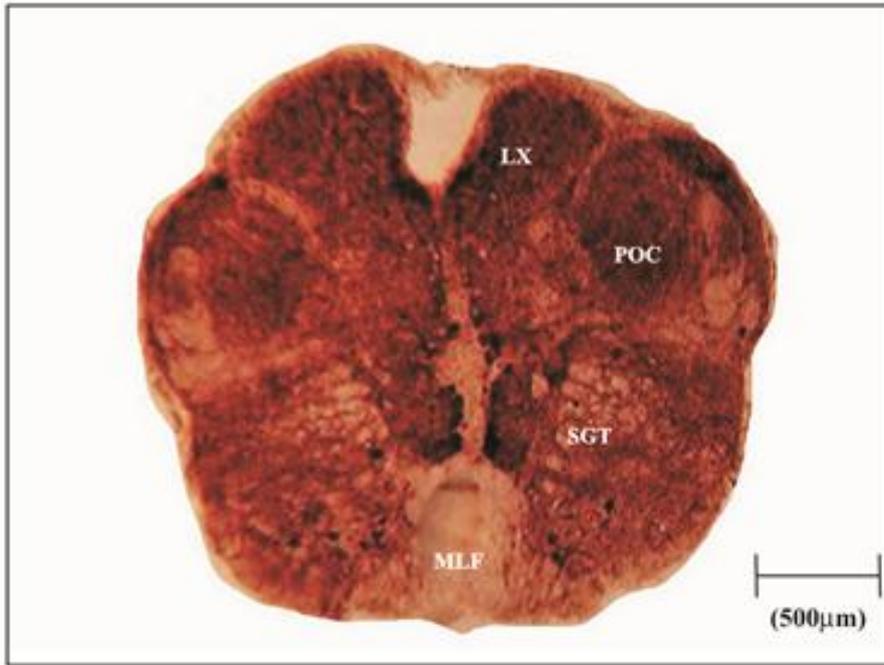

Fig. 5

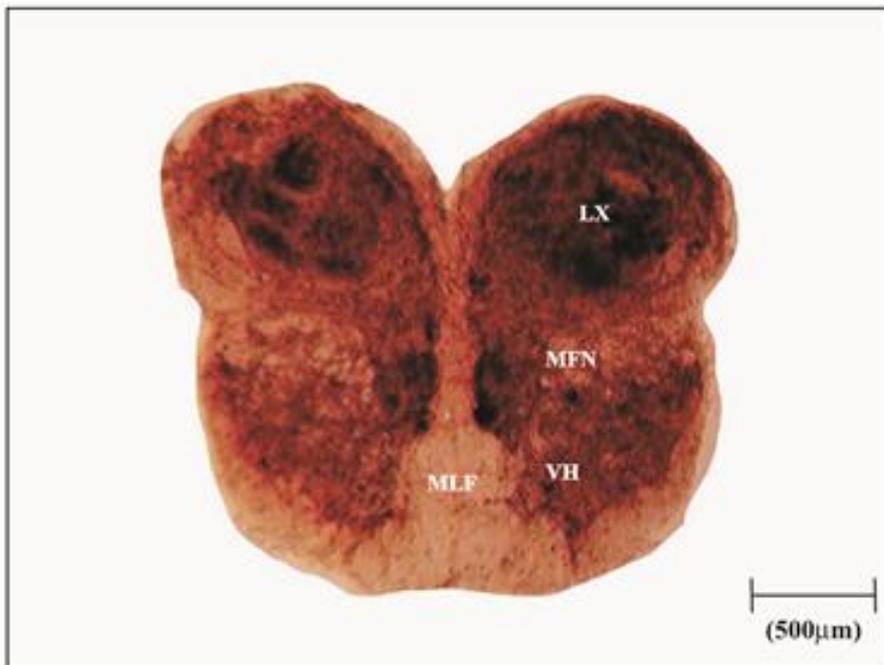

Fig. 6

Fig. 5-6: Photomicrographs of 30 μm thick cryocut transverse sections passing through caudal region of rhombencephalon. 4X

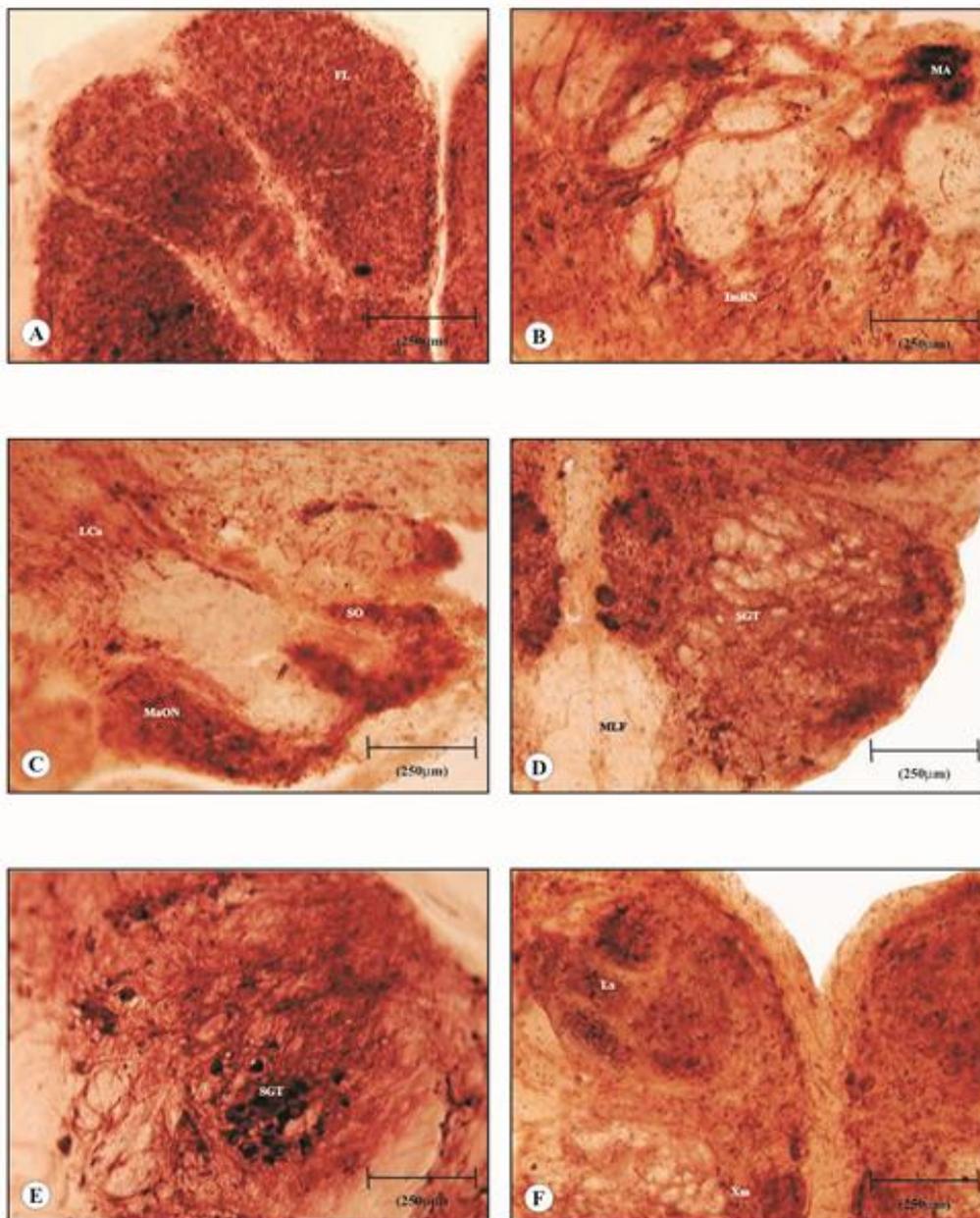

Fig. 7

Fig. 7(A-F): Photomicrographs of 30 μm thick cryocut transverse sections passing through different rhombencephalic areas showing AChE stained nuclei and neuropil. 10X

CONCLUSION

In the present investigations acetylcholinesterase showed a very wide spread intensity in most of the caudal rhombencephalic nuclei from their perykarya, dendrites to the neuropil also. But it was poor to negligible in tracts and commissures. It is interesting to mention that most of the cranial motor nuclei of caudal rhombencephalon are intensely AChE positive as in case of other vertebrates also hence they are considered to

be cholinergic in nature. However few nuclei of octavolateral area showed intense activity in our study like in dog fish also which was contrary to other vertebrates where this area is reported to be non cholinergic thus it may be a primitive feature of vertebrates. In addition, some nuclei in our study were AChE positive unlike other vertebrates; it may be attributed to their cholinceptive nature having innervations from other cholinergic centres.

REFERENCES

- Krnjevic, K., Silver, A., The development of acetylcholinesterase staining in forebrain of the cat. *J physiol Lond*, **175**:22-23(1964).
- Bennet, E.L., Diamond, M.C., Morimoto, H., Herbert, M., Acetylcholinesterase activity and weight measures in fifteen brain areas from six lines of rats. *J Neurochem*, **3**:563-572 (1966).
- Ishii, T., Friede, R.L., A comparative histochemical mapping of the distribution of acetyl cholinesterase and nicotinamide adenine di nucleotide diphorase activities in the human brain. *Inter Rev Neurobiol*, **10**:231-275 (1967).
- Bhatt, D.K., Tewari, H.B., Histochemical mapping of acetylcholinesterase and butyrylcholinesterase in the medulla oblangata and pons of squirrel. *J Neurosci Res*, **3(5-6)**:419-439 (1978).
- Giris, M., Acetylcholinesterase enzyme localization in the amygdala: A comparative histochemical and ultrastructural study. *Acta Ana*, **106(2)**:192-202 (1980).
- Cavanagh, J.B., Lolland, P. Cholinesterase in the chicken nervous system. *Nature*, **190**:735-336 (1961).
- Zuschratter, W., Scheich, H., Distribution of choline-acetyltransferase and acetylcholinesterase in the vocal motor system of zebra finch (*Taeniopygia guttata*). *J Brain Res*, **513**:193-201 (1990).
- Cookson, K.K., Hall, W.S., Heaton, J.T., Brauth, S.E., Distribution of cholineacetyltransferase and acetylcholinesterase in vocal control nuclei of the budgerigar (*Melopsittacus undulatos*). *J Comp Neurol*, **369**:220-235 (1996).
- Sadananda, M., Acetylcholinesterase in central vocal control nuclei of the zebra finch (*Taeniopygia guttata*). *J Biosci*, **29(2)**:189-200 (2004).
- Sethi, J.S., Tewari, H.B., Histochemical mapping of acetylcholinesterase and butyrylcholinesterase in the diencephalon and mesencephalon of *Uromastix hardwickii*. *J Hirnforsch*, **17(4)**:335-349 (1976).
- Sethi, J.S., Tewari, H.B., Histochemical mapping of acetylcholinesterase in the cerebral hemispheres of *Uromastix hardwickii*. *Cell and Mol Biol*, **2**: 263-275 (1977).
- Subhedar, N.K., Rama Krishna, N.S., Pattern of acetylcholinesterase activity in the hypothalamus of the Cobra, *Naja naja*. *J Hirnforsch*, **31(1)**:41-49 (1990).
- Tripathi, A., Srivastava, U.C., Histochemical distribution of acetylcholinesterase in the cerebral hemispheres of Indian wall lizard, *Hemidactylus flaviviridis*. *Annals Neurosci*, **14**: 64-71(2007).
- Contestabile, A., Zannoni, N., Histochemical location of acetylcholinesterase in the cerebellum and optic tectum of four fresh water teleosts. *Histochemistry*, **45**:279-288 (1975).
- Northcut, R.G., Butler, A.B., The diencephalen and optic tectum of the Long nose gar, *Lepisosteus osseous*: Cytoarchitectonics and distribution of acetylcholinesterase. *Brain Behav Evol*, **41**: 57-81 (1993).
- Tripathi, A., Rahman, M., Chakraborty, B., Distribution pattern of acetylcholinesterase in the optic tectum of two Indian air breathing teleosts. *Annals Neurosci*, **20 (1)**:7-9 (2013).
- Soreq, H., Seidman, S., Acetylcholinesterase: New role for an old actor. *Natl Rev Neurosci*, **2**: 294-302 (2001).
- Chub, I.W., Hodgson, A.J., White, G.H., Acetylcholinesterase hydrolyses substance P. *Neuroscience*, **5**:2065-2072 (1980).
- Chub, I.W., Ranieri, E., Hodgson, A.J., White, G.H., The hydrolysis of Leu and Met-enkephalin by acetylcholinesterase. *Neurosci Lett*, **8**:539 (1982).
- Downes, G.B., Grant, M., Acetylcholinesterase function is dispensable for sensory neurite growth but

- is critical for neuromuscular synapse stability. *Dev Biol*, **270**:232-245 (2004).
21. Silman, I., Sussman, J.L., Acetylcholinesterase classical and Nonclassical functions and pharmacology. *Curr open pharmacology*, **5**: 293-302 (2005).
 22. Hedreen, J.C., Bacan, S.J., Price, D.L., A modified histochemical technique to visualize acetylcholinesterase containing axon. *J Histochem Cytochem*, **33**:134-140 (1985).
 23. Pombal, M.A., Marin, O., Gonzalez, A., Distribution of choline acetyltransferase-immunoreactive structures in the lamprey brain. *J Comp Neurol*, **431**: 105-126 (2001).
 24. Anadon, R., Molist, P., Rodriguez-Moldes, I., Lopez, J.M., Quintela, I., Cervino, M.C., Barja, P., and Gonzalez, A., Distribution of choline acetyltransferase immunoreactivity in the brain of an elasmobranch, the lesser spotted dogfish (*Scyliorhinus canicula*). *J Comp Neurol*, **420**: 139-170 (2000).
 25. Clemente, D., Porteres, A., Weruaga, E., Alonso, J.R., Arenzana, E.J., Aikjjon, J., Arevalo, R., Cholinergic elements in the Zebra fish central, nervous system. Histochemical and immunocytochemical analysis. *J Comp Neurol*, **474**: 75-107 (2004).
 26. Perez, S.E., Yanez, J., Marin, O., Anadon, R., Gonzalez, A., Rodriguez-Moldes, I., Distribution of choline acetyltransferase (ChAT) immunoreactivity in the brain of the adult trout and tract-tracing observations on the connections to the nuclei of the isthmus. *J Comp Neurol*, **428**: 450-474 (2000).
 27. Ekstrom, P., Distribution of choline acetyltransferase-immunoreactive neurons in the brain of a cyprinid teleost (*Phoxinus phoxinus* L.) *J Comp Neurol*, **256**: 494-515 (1987).
 28. Brantley, R.K., Bass, A.H., Cholinergic neurons in the brain of a teleost fish (*Porichthys notatus*) located with a monoclonal antibody to choline acetyltransferase. *J Comp Neurol*, **275**: 87-105 (1988).
 29. Marin, O., Smeets, W.J.A.J., Gonzalez, A., Distribution of Choline acetyltransferase immunoreactivity in the brain of anuran (*Rana perezi*, *Xenopus laevis*) and urodele (*Pleurodeles walt*) amphibians. *J Comp Neurol*, **382**: 499-534 (1997).
 30. Medina, L., Smeets, W.J.A.J., Hoogland, P.V., Puelles, L., Distribution of choline acetyltransferase immunoreactivity in the brain of the lizard *Gallotia galloti*. *J Comp Neurol*, **331**: 261-285 (1993).
 31. Tripathi, A., Histochemical mapping of acetylcholinesterase in the Central Nervous System of *Hemidactylus flavivirides*. *Ph.D. Thesis submitted to the University of Allahabad*; pp. 96-115 (2007).
 32. Sorenson, E.M., Parkinson, D., Dahl, J.L., Chiappinelli, V.A., Immunohistochemical location of choline acetyltransferase in the chicken mesencephalon. *J Comp Neurol*, **281**: 641-657 (1989).
 33. Tago, H., McGeer, P.L., McGeer, E.G., Akiyama, H., Hershey, L.B., Distribution of choline acetyltransferase immunopositive structures in the rat brainstem. *Brain Res*, **495**: 271-297 (1989).
 34. Woolf, N.J., Cholinergic systems in mammalian brain and spinal cord. *Prog Neurobiology*, **37**: 475-524 (1991).
 35. Grover, B.G., Sharma, S.C., Organisation of extrinsic tectal connections in the goldfish (*Carassius auratus*). *J Comp Neurol*, **196**: 471-488 (1981).
 36. Luiten, P.G.M., Afferent and efferent connections of the optic tectum in the carp (*Cyprinus carpio* L.) *Brain Res*, **220**: 51-65 (1981).
 37. Wullimann, M.F., Northcutt, R.G., Connections of the corpus cerebelli in the green sunfish and the common goldfish; a comparison of perciform and cypriniform teleosts. *Brain Behav Evol*, **32**: 293-316 (1988).
 38. Hendry, S.H., Jones, E.G., Killackey, H.P., Chalupa, L.M., Choline acetyltransferase-immunoreactive neurons in fetal monkey

- cerebral cortex. *Brain Res*, **465**: 313-317 (1987).
39. Alonso, J.R., Amaral, D.G., Cholinergic innervations of the primate hippocampal formation. I. Distribution of choline acetyltransferase immunoreactivity in the *Macaca fascicularis* and *Macaca mulatta* monkeys. *J Comp Neurol*, **355**: 135-170 (1995).
40. Eaton, R.C., Bombardieri, R.A., Behavioral functions of the Mauthner neuron. In: Faber DS, Triller A, editors. Neurobiology of the Mauthner cells. *New York: Raven Press*, p. 221-244 (1978).
41. Adrio, F., Anadon, R., Rodriguez-Moldes, I., Distribution of choline acetyltransferase (ChAT) immunoreactivity in the central nervous system of a chondrosteian, the Siberian sturgeon (*Acipenser baeri*), *J Comp Neurol*, **426**: 602-621 (2000).